

Case Study 4

Eczema

Patient:

Mature male

History:

Seboherric Eczema for over 30 years

Treatment:

Photizo® Home Unit (642) on wounds protocol once daily

Outcome:

Condition almost completely cured after less than a month



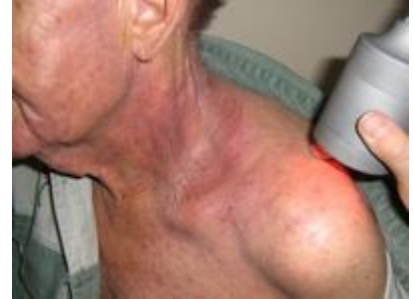

12/01/2007



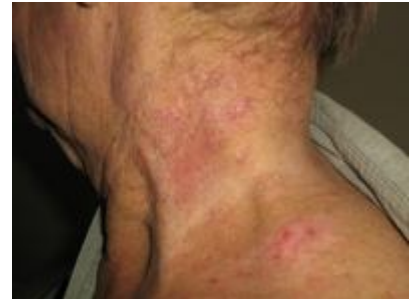

06/02/2007