

Case Study 7

Swelling

Patient:

Young male

History:

Severe lymph oedema and swelling to left lower leg due to and injury to the blood and lymph vessels 1 year prior.

Treatment:

3 light therapy sessions over a period of 5 days

Outcome:

3 treatments produced the result shown



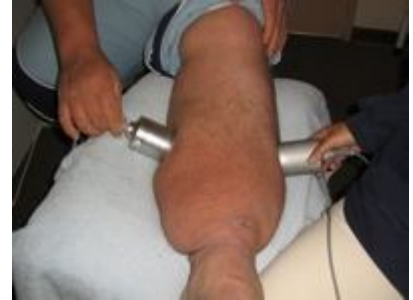

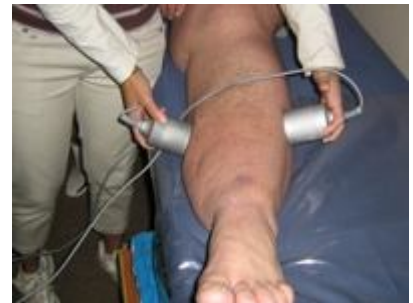

5 days and 3 light therapy sessions later