

## Case Study 3

### Alcoholic and Mild Venous Insufficiency

---

**Patient:**

Adult Male

**History:**

Over one year old ulcer (Alcoholic and mild venous insufficiency). Wound was treated with L-Mesitran Soft over the previous months.

**Treatment:**

On 2 October 2005 Photizo® therapy commenced. The L-Mesitran Soft therapy was continued. The Photizo® was used once a day for 5 minutes.

**Outcome:**

Wound epithelialized on 22 October, 20 days after Photizo® and L-Mesitran Soft treatment (date on sticker incorrect).

---



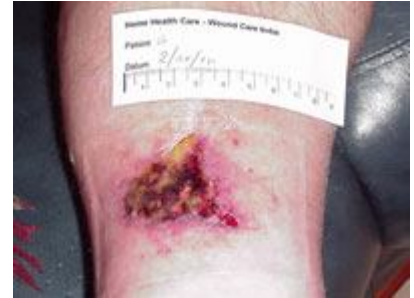

Presenting wound.



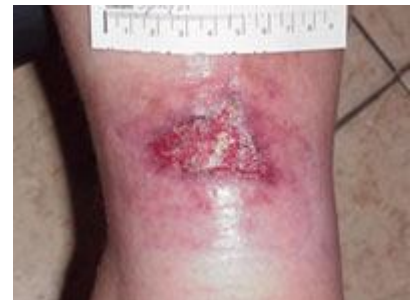

After three days Photizo® and L-Mesitran Soft treatment. Most of the necrotic tissue and fibrin is gone.

